Basic EKG/ECG Rhythms

Common & Formal Rhythm Names	6 Second Rhythm Strip	Identifiers
S H O C K A B L E	V-Fib Ventricular Fibrillation   NO PULSE Rate: Unmeasurable	Irregular, No P Wave, No QRS
	V-Tach Ventricular Tachycardia  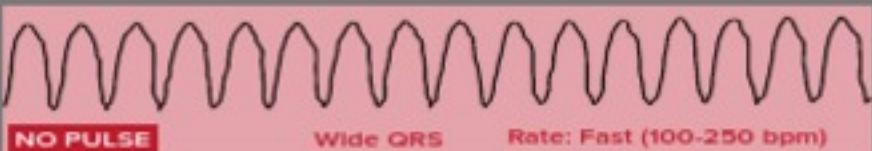 NO PULSE Wide QRS Rate: Fast (100-250 bpm)	Regular, No P Wave, Wide QRS
	Torsade de Pointes Type Of Ventricular Tachycardia   NO PULSE Rate: Very Fast (200-250 bpm) Tall and Short Waves	Irregular, No P Wave, Wide QRS
*Synchronized Cardioversion possible for SVT if medication ineffective.		
SVT* Supraventricular Tachycardia	 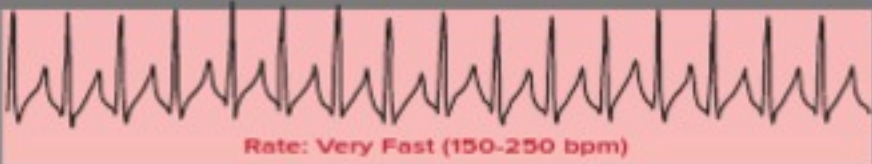 Rate: Very Fast (150-250 bpm)	Regular, P Wave Hidden, Normal QRS
STEMI ST Elevation Myocardial Infarction	  ST Elevation	Reg or Irreg, P Wave, ST Elevated
A-Fib Atrial Fibrillation	 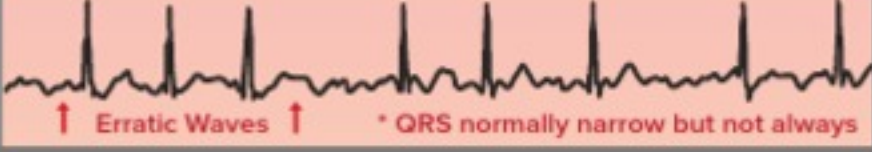 ↑ Erratic Waves * QRS normally narrow but not always	Irregular, No P Wave, Normal QRS*
A-Flutter Atrial Flutter	 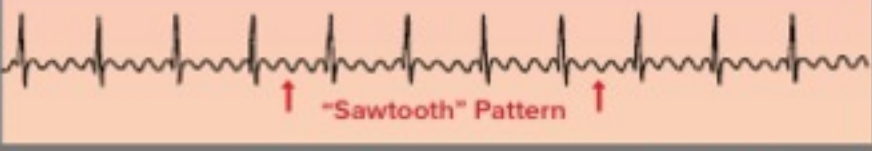 ↑ "Sawtooth" Pattern	Reg or Irreg, No P Wave, Normal QRS
PVC Premature Ventricular Contraction	 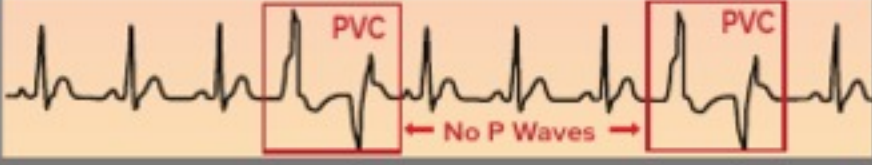 ← No P Waves →	Irregular, No P Wave, Wide QRS
Sinus Brady Sinus Bradycardia	  Rate: Slow (<60 bpm)	Regular, P Wave, Normal QRS
Sinus Tach Sinus Tachycardia	 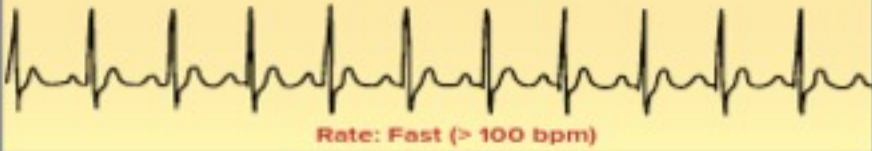 Rate: Fast (> 100 bpm)	Regular, P Wave, Normal QRS
NSR Normal Sinus Rhythm	 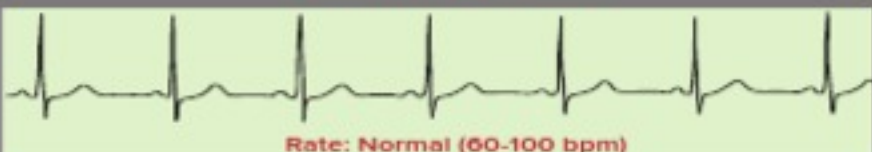 Rate: Normal (60-100 bpm)	Regular, P Wave, Normal QRS