Human Skeletal System



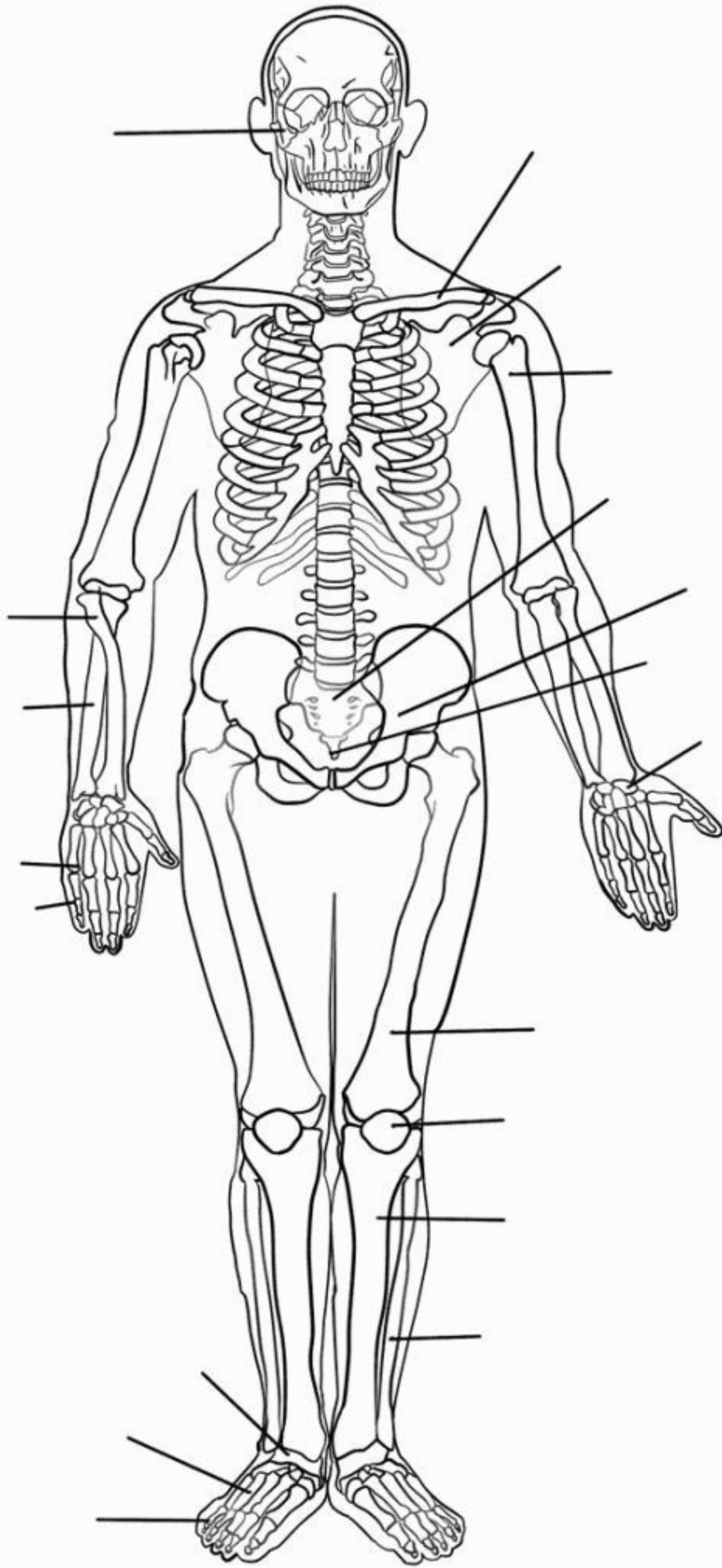

Word Bank

Ulna
Tibia
Fibula
Femur
Radius

Patella
Scapula
Sacrum
Coccyx
Clavicle

Humerus
Hip bone
Phalanges
Phalanges
Tarsal bones

Carpal bones
Auditory ossicles
Metatarsal bones
Metacarpal bones